

## Digital Myxoid Cyst (Mucous Cyst)

## Pearls

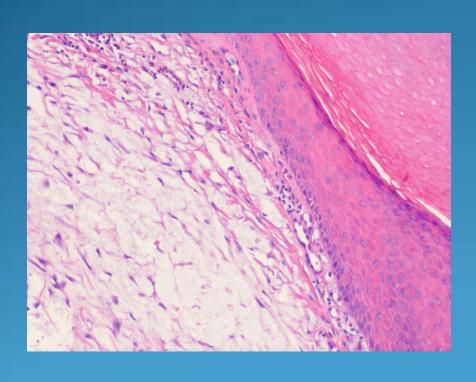

Acral location

Not true cyst, no epithelial lining

Pool of mucin

More mucinosis than digital fibrokeratoma